KEY RELATIONS IN SUPERIOR MEDIASTINUM IN PROGRESSIVE LAYERS

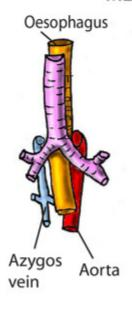

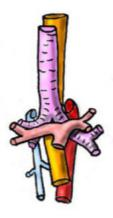

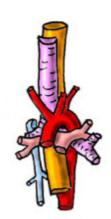

Arch of aorta added



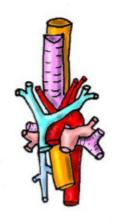

Superior vena cava & brachiocephalic veins added

