Mediastinum & Lung Impressions

MEDIASTINUM

The area in the thorax that lies between the lungs BUT does not extend above the first rib



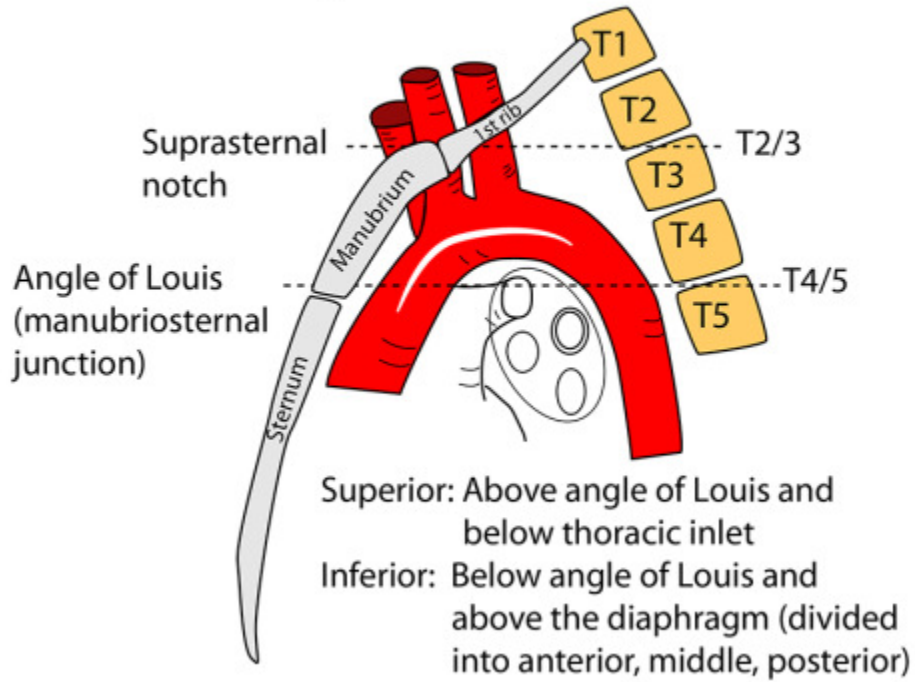

RIGHT LATERAL VIEW OF MEDIASTINUM



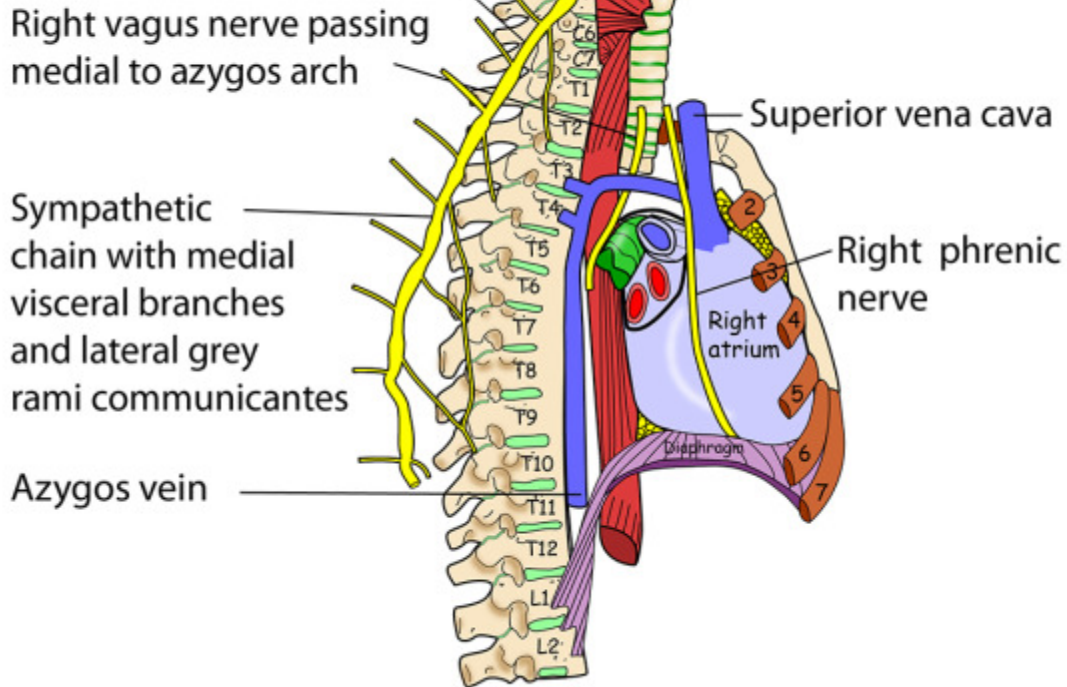

LEFT LATERAL VIEW OF MEDIASTINUM



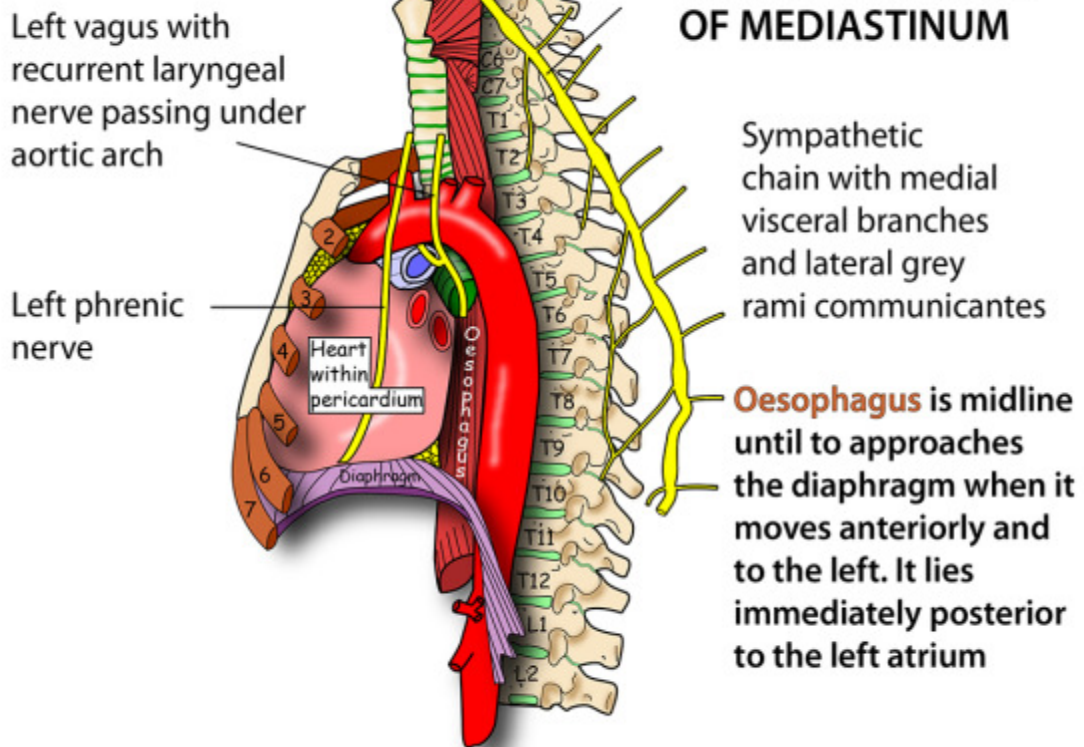

LATERAL & POSTERIOR SURFACES OF LUNGS



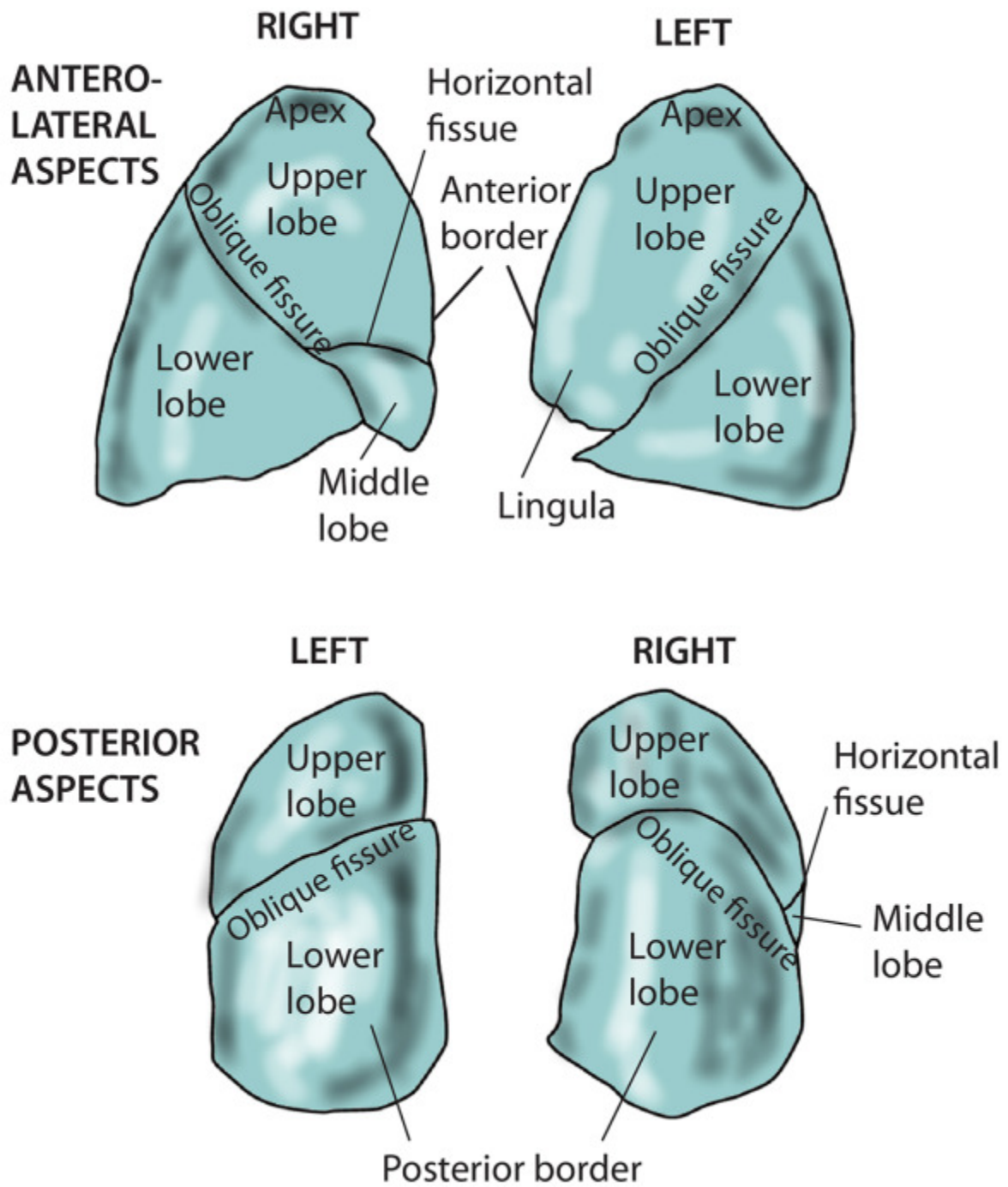

MEDIAL SURFACE OF RIGHT LUNG (Postmortem impressions)



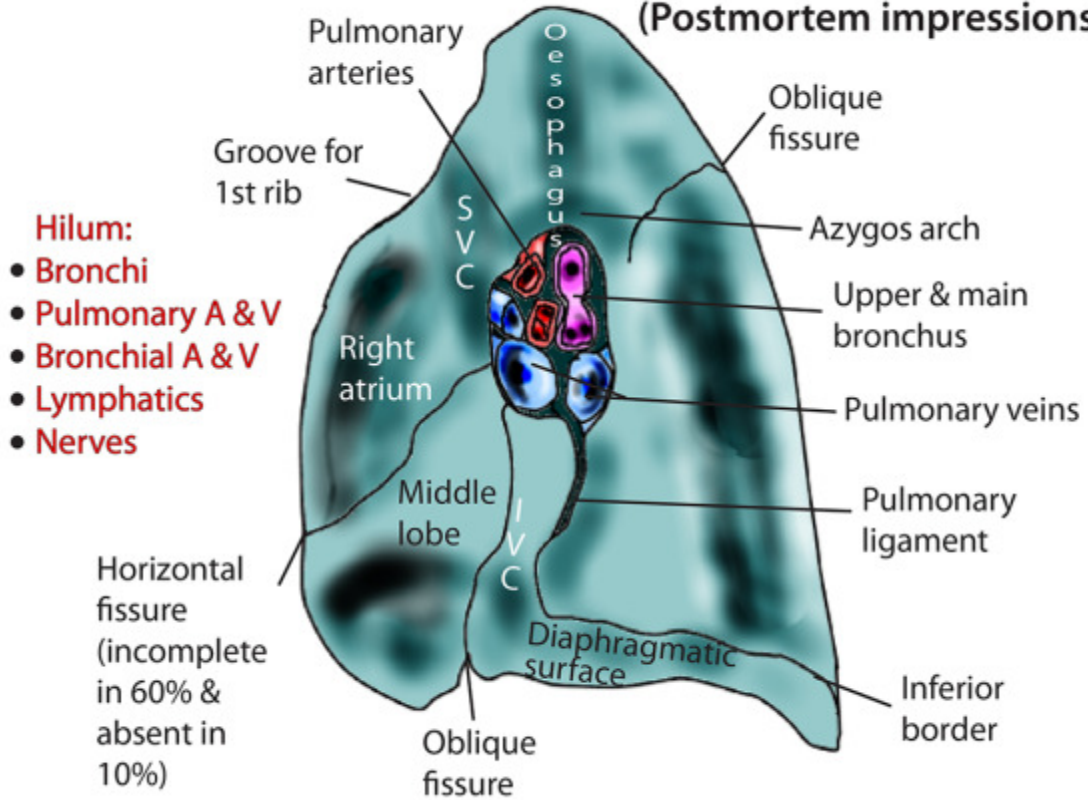

MEDIAL SURFACE OF LEFT LUNG (Postmortem impressions)

